



**PATIENT PRESENTING CLINICAL SIGNS**

Wilma Maynard History: Vomiting.  
Physical Examination: N/A.  
**SPECIES** Urinalysis: N/A.  
Feline CBC: N/A.  
**BREED** Serum Biochemistry: N/A  
Maine Coon Radiographic Findings: Foreign body vs severe ileus.

**SEX**

FS

**AGE**

1 year

**WEIGHT**

4.85 kg

**INTERPRETED BY**

Remo Lobetti, BVSc,  
MMedVet (Med), PhD, Dipl.  
ECVIM

**ULTRASONOGRAPHIC EXAMINATION OF THE ABDOMEN**

**Urinary System**

Full urinary bladder with a normal thickness and appearance of the wall. Normal anechoic urine with no sediment or uroliths evident.

Normal trigone area, proximal urethra, and iliac blood vessels.

Normal iliac lymph nodes. Ureters not visualized.

Normal renal size, echogenic appearance, cortico-medullary differentiation, pelvis, and capsule.

**Reproductive System**

N/A.

**Adrenal Glands**

Poorly visualized.

**Spleen**

Normal size and echogenic appearance. Smooth homogenous parenchyma, smooth curvi-linear capsule, and normal vasculature. No evidence of inflammatory, neoplastic, infarction, or infiltrative changes noted

**Liver**

Normal size, echogenic appearance, and portal markings. No nodules or masses evident. Full gall bladder containing normal anechoic bile. Normal thickness and echogenic appearance of the gall bladder wall. Normal bile duct.

**Gastrointestinal**

Fluid-filled stomach and proximal small intestine with normal wall thickness, no loss of wall layering, and poor peristaltic activity. No obvious intestinal obstruction evident. Normal appearance of the ileo-cecal junction and colon.

**IMAGING PERFORMED BY**

Dr Massa

**HOSPITAL NAME**

Animal Emergency Hospital  
Volusia

**REFERRING VET**

Dr Massa

**INVOICE**

303060

**DATE**

6/24/22



**PATIENT** *Pancreas*

Wilma Maynard Poorly visualized.

**SPECIES** *Free Abdomen*

Feline No mesenteric lymphadenomegaly.  
No ascites.

**BREED**

Maine Coon

**SEX**

FS

**AGE**

1 year

**WEIGHT**

4.85 kg

**INTERPRETED BY**

Remo Lobetti, BVSc,  
MMedVet (Med), PhD, Dipl.  
ECVIM

**IMAGING PERFORMED BY**

Dr Massa

**HOSPITAL NAME**

Animal Emergency Hospital  
Volusia

**REFERRING VET**

Dr Massa

**INVOICE**

303060

**DATE**

6/24/22

**ULTRASONOGRAPHIC FINDINGS**

Primary Findings:

- Gastro-enteropathy

Secondary Findings:

- None.

**INTERPRETATION OF THE FINDINGS & FURTHER RECOMMENDATIONS**

The most likely etiology for the gastro-enteropathy would be non-specific gastro-enteritis (viral, bacterial, helminths, toxins, dietary indiscretion), with *Helicobacter* gastritis, inflammatory bowel disease, and dietary hypersensitivity less likely differential diagnoses.

Further assessment would be fecal analysis and if there is not a satisfactory improvement then endoscopy of the upper GI tract with biopsies. Although there is no obvious intestinal obstruction, repeating the ultrasound after 24 hours and if there is still ongoing fluid distension, then a laparotomy should be considered.

Specific therapy would be dependent on an etiological diagnosis. Symptomatic therapy would be fluid therapy and correction of electrolyte anomalies (as needed), anti-emetics, and feeding and an intestinal diet.



**PATIENT IMAGES**

Wilma Maynard **Stomach**

**SPECIES**

Feline

**BREED**

Maine Coon

**SEX**

FS

**AGE**

1 year

**WEIGHT**

4.85 kg

**INTERPRETED BY**

Remo Lobetti, BVSc,  
MMedVet (Med), PhD, Dipl.  
ECVIM

**IMAGING PERFORMED BY**

Dr Massa

**HOSPITAL NAME**

Animal Emergency Hospital  
Volusia

**REFERRING VET**

Dr Massa

**INVOICE**

303060

**DATE**

6/24/22



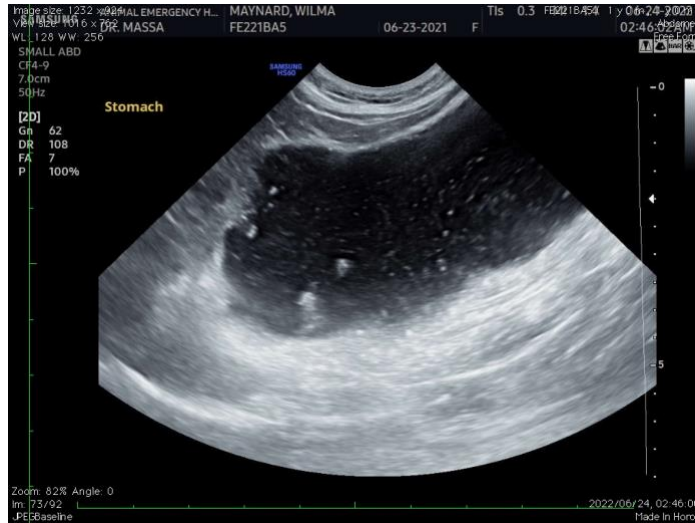

**Small Intestine**



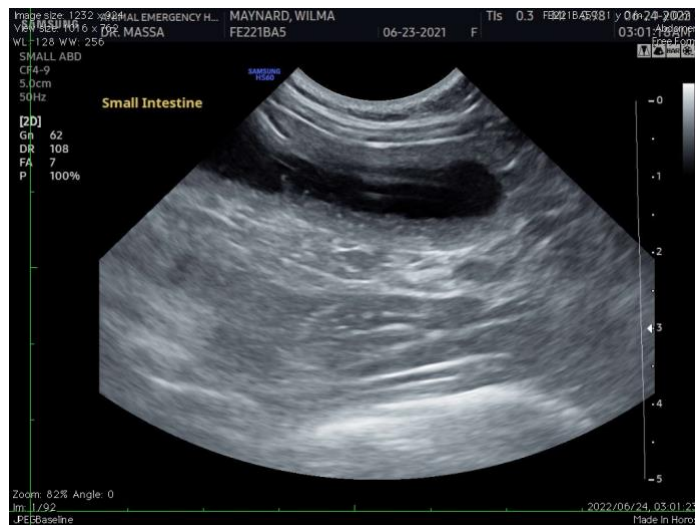

The information and recommendations provided are based on the images presented by the referring veterinarian. No evaluation can be communicated regarding pathology that was not visible in the image/video clips provided.

Thank you for this referral. If the clinical or image interpretation does not parallel your findings or if I can be of any further assistance, please contact me.

**Remo Lobetti, BVSc, MMedVet (Med), PhD, Dipl. ECVIM (Internal Medicine)**  
[rlobetti@mweb.co.za](mailto:rlobetti@mweb.co.za)